Soft Tissue Tumors

Adipocytic

Lipoma

Benign adipocytic tumor

Most are <u>mature "white fat"</u> with a single large lipid droplet. Common. Usually superficial/subcutaneous.

May recur.

Although clinically form a mass, may be indistinguishable histologically from normal fat (so can sign out as "Mature adipose tissue, compatible with lipoma")

Molecular: Various chromosomal aberrations

Specific types:

<u>Angiolipoma</u>—Fat + prominent branching network of <u>vessels</u>, often with <u>fibrin thrombi</u>. Usu. <u>Tender</u> nodule on forearm.

<u>Spindle Cell Lipoma</u>—Fat + <u>bland spindle cells</u> with a variably myxoid background. Can be fat-poor.

Note, these two subtypes $(\uparrow \downarrow)$ exist on a spectrum. Classically, they are seen in older men in a "cape-like" distribution (neck, shoulder, back). Spindled and floret cells stain with CD34.

<u>Pleomorphic Lipoma</u>—Spindle cell lipoma + <u>scattered, bizarre giant cells</u> that frequently with <u>floret-like</u> arrangement of multiple hyperchromatic nuclei

Chondroid Lipoma—Fat + round cells in a myxochondroid background.

Neural fibrolipoma—Fat+ fibrous tissue growing in nerves. Usu. in arms.

<u>Myelolipoma</u>—Fat + bone marrow elements. Most common in adrenal medulla.

<u>Lipoblastoma</u>—Occurs in infants and resembles fetal adipose tissue. Lobules of immature fat cells separated by connective tissue septa with a loose myxoid appearance.

Myolipoma — Fat + smooth muscle bundles

<u>Hibernoma</u>—<u>Brown fat (multiple</u> small vacuoles within polygonal cells with distinct cell membranes).

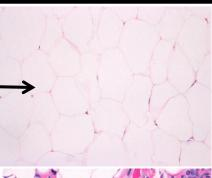

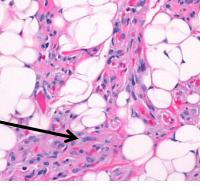

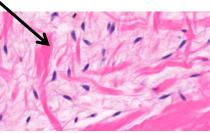

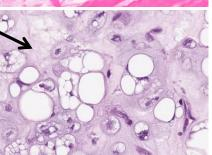

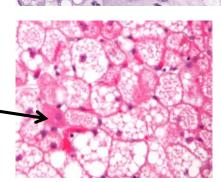

Atypical Lipomatous Tumor/Well-Differentiated Liposarcoma

Most common adult sarcoma. Usually elderly.

Non-metastasizing (but recur/grow).

Deep soft tissue, most common in extremity, use ALT term, easier to excise, curable and less likely to recur).

In retroperitoneum, use WDL term, harder to excise, basically incurable.

Variable amount of <u>lipoblasts</u> (cytoplasmic lipid-rich droplets with a hyperchromatic, indented/scalloped nucleus).

Can be lipoma-like (resembling mature fat), sclerotic (fibrous areas, often with scattered <u>hyperchromatic atypical cells</u>), or inflammatory (with associated brisk inflammatory infiltrate).

Molecular: Giant marker and ring chromosomes that contain amplified regions of 12q including MDM2 and CDK4 → Test for with MDM2 or CDK4 IHC, or, more commonly, MDM2 FISH for gene amplification. P16 is a sensitive (but not specific) marker as it is downstream from CDK4, so it is overexpressed.

Can De-differentiate (see below).

Fatty Tumors to FISH for MDM2

Lipomatous tumors with equivocal cytologic atypia

Recurrent lipomas

Deep lipomas without atypia that exceed 15 cm

Retroperitoneal or intra-abdominal lipomatous tumors lacking cytologic atypia (Although retroperitoneal lipomas DO exist, they are very rare and a diagnosis of exclusion)

(No need to FISH classic cases with lipoblasts and/or atypia)

Dedifferentiated Liposarcoma

Contain an ALT/WDL component, with an abrupt transition to another component, which is usually an undifferentiated pleomorphic sarcoma (sometimes fibrosarcoma, or lower grade sarcoma).

Some say de-differentiated area should have a mitotic count of at least 5 mitotic figures per 10 high-power fields.

Molecular: Same 12q amplifications as in ALT/WDL (but with more superimposed), so can use same FISH.

Has Metastatic potential in addition to being more locally aggressive.

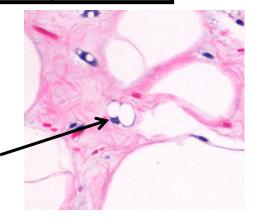

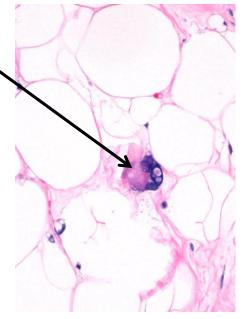

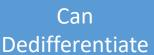

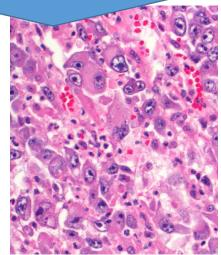

Myxoid Liposarcoma

Usu. younger and on the lower extremity

Resemble developing fat:

Multinodular proliferation of round cells

Abundant myxoid matrix,

Chicken-wire vasculature, -

multivacuolar and univacuolar lipoblasts

As get higher grade → lose myxoid component → composed of primarily round cells → "Round cell liposarcoma".

Molecular: <u>FUS-DDIT3 fusions</u> (do FUS break apart FISH)

Outcome: Higher round cell component ->

worse outcome. Can metastasize.

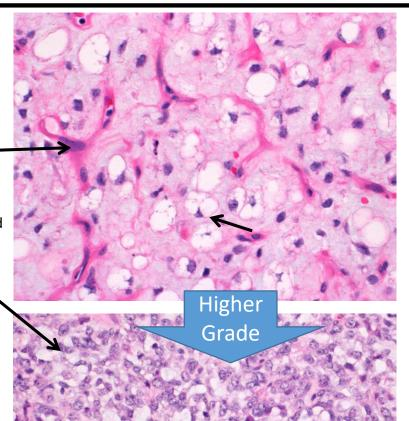

Pleomorphic Liposarcoma

Least common liposarcoma.

Essentially, an undifferentiated pleomorphic sarcoma, but with scattered <u>lipoblasts</u>.

Extreme pleomorphism including bizarre giant cells.

Malignant with frequent metastases.

Molecular: Complex structural chromosomal rearrangements.

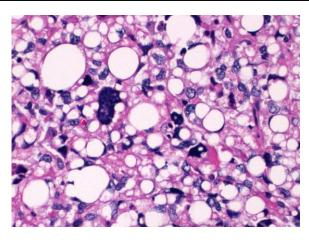

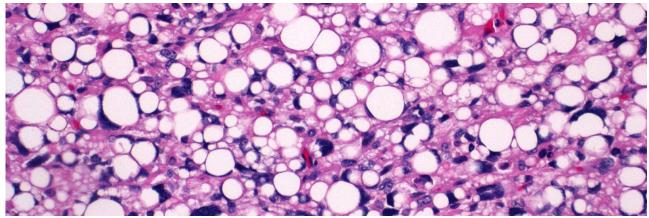

Fibroblastic/Myofibroblastic

Nodular Fasciitis

Benign, self-limited, "<u>transient neoplasia</u>."

Rapidly growing, mass-forming subcutaneous lesion, sometimes after trauma, that <u>self-regresses</u>. Often upper extremity or head and neck of kids or young adults.

Can be misdiagnosed as a sarcoma because of rapid growth and mitotic activity. Previously thought to be reactive.

Bland spindled to stellate cells with variably cellular "<u>tissue</u> culture-like" pattern.

"Torn stroma" resembling "S" and "C" shapes.

Extravasated RBCs.

Pale nuclei with prominent nucleoli.

Older lesions may be scarred/collagenous.

Molecular: MYH9-<u>USP6 gene fusions</u> (do USP6 break apart FISH).

IHC: Actin (+) (as myofibroblastic), but desmin (-).

Specific variants: Ossifying fasciitis (with metaplastic bone), Cranial fasciitis (on scalp of infants), and intravascular fasciitis (in vessels).

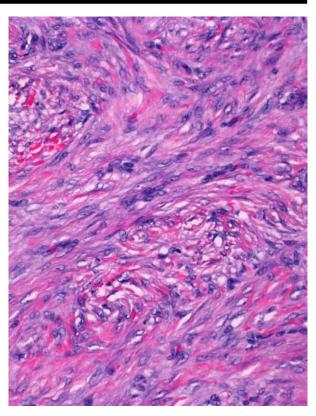

Proliferative Fasciitis/Myositis

Benign. Subcutaneous soft tissue of adults usu. on arm.

Like nodular fasciitis (tissue culture-like)

Prominent large, basophilic ganglion-like cells with one or two vesicular nuclei and prominent nucleoli.

IHC: Similar to Nodular fasciitis. Not true ganglion cells (negative S100, etc...)

If in muscle, use "Proliferative myositis."

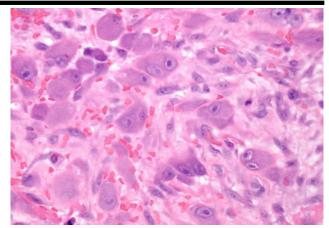

Ischemic Fasciitis

"Pseudosarcomatous" (Benign/reactive) proliferation overlying bony prominences of elderly and/or immobile patients.

Often shoulder or sacral site \rightarrow intermittent ischemia with breakdown/regenerative changes.

Zonal growth with central necrosis surrounded by proliferating blood vessels and fibroblasts/myofibroblasts.

Can see scattered hyperchromatic atypical cells and mitoses, but no atypical mitoses.

Elastofibroma

Benign (likely reactive/degenerative pseudotumor). Usually under scapula of elderly patient.

Eosinophilic collagen and Elastin.

Occasional fibroblasts, myxoid material, and fat.

Elastic fibers have a degenerative, "beaded" appearance

that can fragment into flower-like disks

Stains: Can highlight Elastin with EVG.

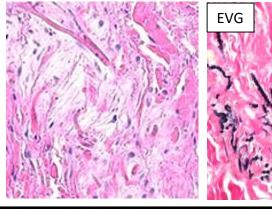

Nuchal-type Fibroma

Benign. Usu. <u>Posterior neck of adults</u>. Painless mass.

<u>Almost acellular</u> densely collagenized with rare fibroblasts. Somewhat ill-defined entrapping adjacent structures.

IHC: Spindled cells usu. (+) CD34 and CD99. (-) actin.

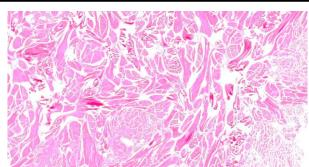

Gardner-associated Fibroma

Benign. Usually back of younger patient.

Strong association with FAP and desmoid tumors (Gardner syndrome).

Histologic overlap with nuchal-type fibroma.

<u>Densely collagenized</u> with sparse spindled cells with interspersed lobules of fat.

Can entrap other structures at periphery.

IHC: Spindled cells usu. (+) CD34 and CD99. Often nuclear β -catenin (like desmoids!)

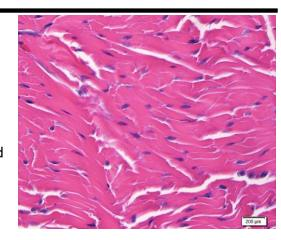

Fibrous Hamartoma of Infancy

Benign superficial fibrous lesion occurring during first 2 years of life

3 components in organoid growth pattern:

- 1)Intersecting bands of <u>mature fibrous tissue</u>, comprising spindle-shaped myofibroblasts and fibroblasts
- 2) Nests of <u>immature round, ovoid, or spindle cells</u> within loose stroma
- 3) Interspersed mature fat

Molecular: EGFR exon 20 insertion/duplication

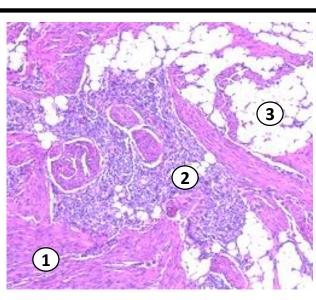

Fibroma of Tendon Sheath

Benign. Slowly growing <u>mass on tendon</u> sheath or aponeuroses.

Usu. adults, under 2 cm, and on extremities, often hand.

Well-circumscribed, lobulated.

Mostly <u>hypocellular with spindled cells</u> in densely collagenized stroma.

Characteristic <u>cleft-like areas spaces</u>, possibly vascular.

IHC: variable actin and CD68

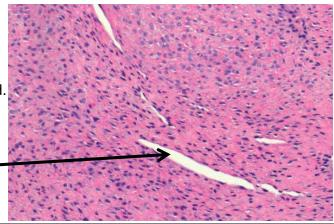

Calcifying Aponeurotic Fibroma

Benign. Primarily in Children. Can recur.

Slow-growing, painless mass on hands or feet attached to <u>aponeurosis</u>, <u>tendons</u>, or fascia

Variable cellularity throughout lesion.

Plump, bland fibroblasts with dense collagen.

<u>Distinct areas of calcification and cartilage formation</u>. Infiltrative growth.

Molecular: FN1-EGF fusions

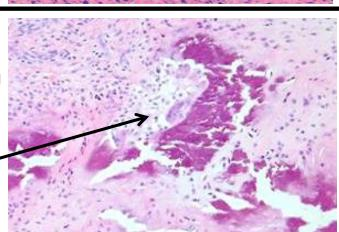

Fibromatosis

Benign (never metastasize), but <u>infiltrative with strong tendency to</u> <u>recur</u>.

2 Major Divisions:

<u>Superficial</u>: E.g., Palmar, plantar, penile. Small. Slowly-growing. Usu. older.

<u>Deep ("Desmoid-type")</u>: E.g., Abdominal, mesenteric. More <u>aggressive</u>. High-recurrence rate (>50%). Involve deep structures. Usu. younger. Interestingly, microscopic margins do NOT predict recurrence.

<u>Infiltrative growth</u> into surrounding structures (esp. skeletal muscle). <u>Broad, sweeping fascicles.</u>

Uniform spindled cells with small, pale nuclei with pinpoint nucleoli. Moderate amounts of collagen, surrounding cells, in slightly myxoid background.

With age, less cellular and more collagen.

Microhemorrhages and scattered chronic inflammation.

IHC: Nuclear β -catenin (more cells with deep than superficial). Some actin (+)

Molecular: Deep fibromatosis is associated with FAP and mutations in the APC/ β -catenin (CTNNB1) pathway

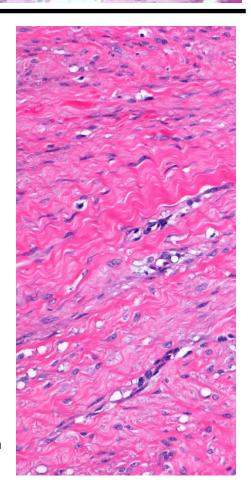

Inflammatory Myofibroblastic Tumor

Borderline malignancy (tend to recur, rarely metastasize).

Most common sites: Lung, mesentery, omentum. Any age, but more common in children.

<u>Bland spindled</u> to stellate cells in myxoid to hyalinize stroma. Can have loose, fascicular, or storiform growth. Prominent lymphoplasmacytic infiltrate.

Most cells bland, but sometimes large cells with prominent nucleoli.

IHC: Variable staining with actin/desmin. ALK (+) in ~50%

Molecular: ~50% have ALK gene rearrangements.

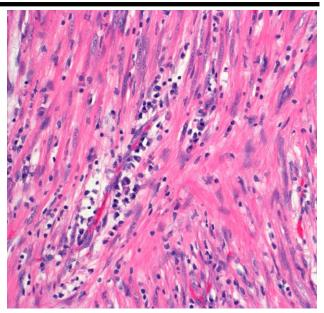

Fibrosarcoma (Adult)

"Almost defined out of existence" – Dr. Richard Kempson (Many tumors previously called fibrosarcoma have been reclassified as synovial sarcoma, UPS, fibromatosis, or MPNST)

Now a diagnosis of exclusion! Must do work up to exclude other diagnoses (IHC and FISH).

Uniform spindled cells with fascicular to herringbone growth. Interwoven collagen fibers.



No specific IHC of molecular.

Can get *Fibrosarcomatous* transformation of DFSP→ Loses storiform pattern and CD34 to become herringbone fibrosarcoma.

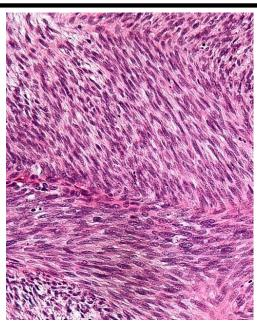

Infantile Fibrosarcoma

Malignant. <u>Newborns</u> (congenital) or infants. Usu. extremities.

Sheets of <u>tightly packed spindled cells</u> with herringbone appearance. Little pleomorphism. Mitoses present. Often lymphocytic infiltrate.

Molecular: <u>ETV6-NTRK3 fusions</u> (also seen in cellular mesoblastic nephroma)

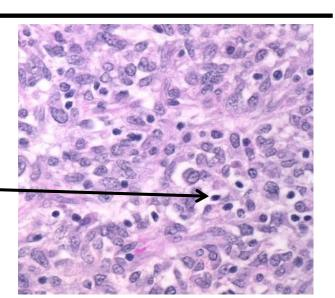

Myxofibrosarcoma

Old name: Myxoid Malignant Fibrous Histiocytoma (MFH)

Malignant. Slow-growing mass on extremity of elderly.

Multinodular growth.

Myxoid background with varying cellularity (usually low).

Stellate to spindled cells with

<u>hyperchromatic</u>, <u>pleomorphic</u> nuclei with indistinct pink cytoplasm.

Characteristic <u>curvilinear vessels</u> that the tumor cells attach to like "melting wax."

IHC: focal actin

Molecular: Complex karyotype

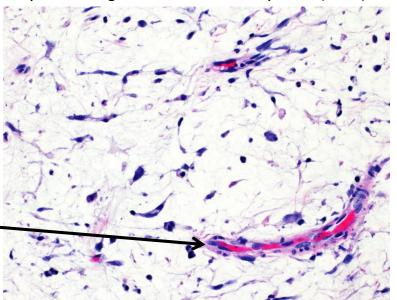

Low-grade Fibromyxoid Sarcoma

Malignant. Deep soft tissues of extremity of young to middle-aged adults.

Recur and can have late metastases.

<u>Varying fibrous and myxoid areas</u>, mostly fibrous though.

Bland spindled cells with small hyperchromatic nuclei.

Myxoid areas <u>have curvilinear</u>, <u>branching</u> <u>capillaries</u>.

Can have large collagenous rosettes.

IHC: (+) MUC4, often EMA

Molecular: FUS-CREB3L2 fusions (do FUS FISH)

Old/alternative name: Hyalinizing Spindle Cell Tumor with Giant Rosettes

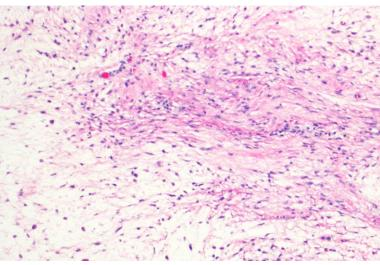

Sclerosing Epithelioid Fibrosarcoma

Malignant. Deep soft tissue of limbs.

<u>Densely hyalinized stroma with epithelioid cells</u> arranged in cords and nests.

Cells have scant clear cytoplasm and angulated nuclei.

IHC: (+) MUC4, often EMA

Molecular: Somewhat diverse—many cases have FUS or

EWSR1 and CREB fusions

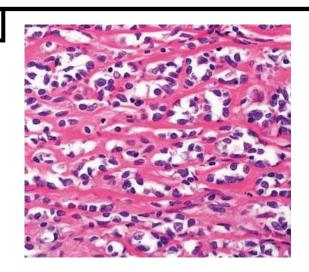

Nerve Sheath Tumors

Schwannoma

Benign. Often <u>associated with nerve</u>. Usu. adults. Composed entirely of well-differentiated Schwann cells. Very low risk of transformation.

Usually solitary and sporadic. NF2 associated with bilateral vestibular schwannomas.

Typically encapsulated.

Alternating compact spindle cells (Antoni A) and hypocellular less orderly areas (Antoni B)

Rows of nuclear palisading → <u>Verocay bodies.</u>
Axons not present in lesion → pushed to periphery.
Hyalinized blood vessels and <u>lymphoid aggregates</u> common.

IHC: <u>Strong, diffuse S100,</u> scattered CD34, moderate calretinin. Neurofilament highlights displaced axons at periphery.

Subtypes:

"Ancient change" - Degenerative atypia with large, hyperchromatic nuclei, but no mitoses

Cellular - Exclusively Antoni A areas.

Melanotic – contain melanosomes, so stain with melanocytic markers. Often epithelioid. Higher risk of transformation.

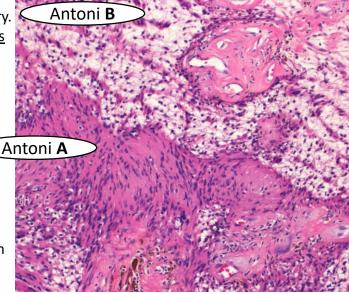

Neurofibroma

Benign. Most commonly solitary and sporadic.

Multiple NF is a hallmark of neurofibromatosis type 1 (NF1), also known as von Recklinghausen disease.

Higher, but still low, risk of transformation.

Can be cutaneous (most common), intraneural, or diffuse.
Plexiform NF→ almost exclusively in NF1; higher risk of MPNST.

<u>Mixture</u> of Schwann cells, perineurial-like cells, fibroblastic cells, and entrapped axons.

Randomly oriented spindled cells with wavy, hyperchromatic nuclei.

Often <u>hypocellular</u> and variably myxoid

Thin and thick collagen strands ("shredded carrot collagen") Entrapped axons are overrun by lesion and scattered throughout.

IHC: <u>Diffuse S100 (+)</u> (but less so than schwannoma). Moderate CD34. Neurofilament shows entrapped axons within lesion.

Types: Can be pigmented or show ancient change.

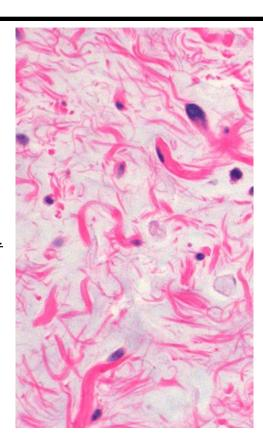

Perineurioma

Benign. Can be intraneural or soft tissue. Sporadic.

Spindle cell proliferation with characteristic <u>long</u>, <u>thin</u>, <u>delicate</u>, <u>bipolar processes</u>.

Wavy/tapering nuclei. Perivascular whorls.

IHC: EMA , Claudin-1, and GLUT-1 (+), Occasional

CD34. S100 (-)

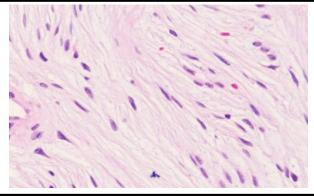

Granular Cell Tumor

Benign neoplasm with neuroectodermal differentiation.

Epithelioid to spindled cells with <u>abundant eosinophilic granular</u> cytoplasm highlighted by PASd

Full of lysosomes due to <u>inactivating mutations in ATP6AP1</u> or 2 (makes it so can't break down lysosomes) → granular appearance

Stains: (+) S100, CD68, Inhibin, Calretinin

Congenital (Gingival) Granular Cell Tumor (Congenital Epulis): Although looks similar, S-100 (-), located on gingiva at birth.

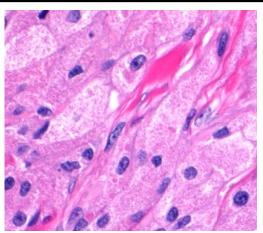

Ganglioneuroma

Benign. Usually posterior mediastinum or retroperitoneum. <u>No</u> immature neuroblastic element (unlike ganglioneuroblastoma). Although some likely represent matured neuroblastoma, it is thought that most are *de novo*.

Mature ganglion cells in neuromatous stroma (unmyelinated axons with Schwann cells).

When multiple/diffuse and/or syndrome-related (MEN 2b, Cowden, and NF1)→ Ganglioneuromatosis

Stains: Schwann cells (+) S100, Ganglion cells (+) Synaptophysin, neurofilament

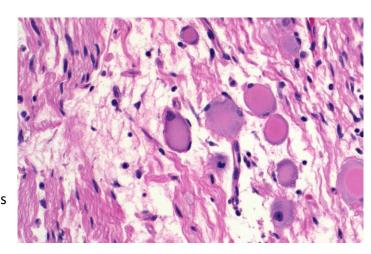

Traumatic (Amputation) Neuroma

Non-neoplastic nerve proliferation <u>after</u> <u>trauma</u> (nerve is growing to try to reestablish connection).

Haphazard proliferation of nerve fascicles including axons and perineurial cells.

Damaged nerve often easily identified.

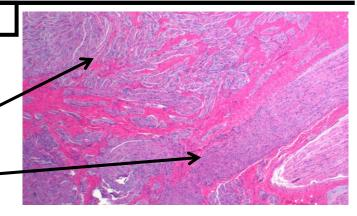

Malignant Peripheral Nerve Sheath Tumor (MPNST)

Malignant. Adults. Frequently in setting of **NF1**. Often poor prognosis.

Must <u>arise from a peripheral nerve or pre-existing</u> <u>peripheral nerve sheath tumor</u> or display histologic/IHC evidence of nerve sheath differentiation.

Variable appearance, can resemble undifferentiated pleomorphic sarcoma or fibrosarcoma.

Spindled cells arranged in sweeping fascicles.

Densely cellular areas alternate with less cellular areas giving a "marble-like" effect.

Can have herringbone architecture.

Wavy, buckled nuclei.

Geographic necrosis and/or mitotic activity (often greater than 10/10 HPFs)

IHC: Patchy S100 and SOX10.

<u>Loss of H3K27me3 expression</u> (associated with worse prognosis. Not entirely specific—see with SUZ12 and EED gene inactivation)

Subtypes:

MPNST with rhabdomyoblastic differentiation ("Malignant triton tumor")

MPNST with glandular differentiation

Epithelioid MPNST—composed of polygonal, epithelioid cells. Unique strong, diffuse S100 staining

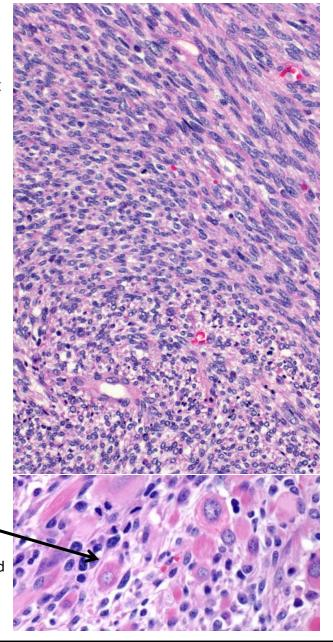

Other Nerve Sheath Tumors

Nerve Sheath Myxoma: Benign. Superficial, myxoid. Irregular, slow-growing nodules separated by fibrous bands containing spindled cells in myxoid matrix. S100 (+)

Ectopic Meningioma: Benign. Essentially a meningioma in soft tissue. Whorled architecture. Oval nuclei. Occasional nuclear pseudoinclusions. IHC: EMA, PR, and SSTR2A (+)

Palisaded encapsulated neuroma (Solitary circumscribed neuroma): Benign. Dermal tumor, often on head/neck. Lobular with sharply demarcated borders. Composed of axons, Schwann cells, and perineural fibroblasts.

Perivascular Tumors

Glomus

Benign. Tumor derived from glomus body (specialized AV anastomosis that regulates heat).

Often red-blue nodules in the deep dermis of extremities. fingers/toes. Often painful.

Very richly <u>vascular</u> network separating tumor cell nests. <u>Distinctive cells with round nuclei and eosinophilic cytoplasm.</u>

IHC: Actin (+) other smooth muscle markers variable.

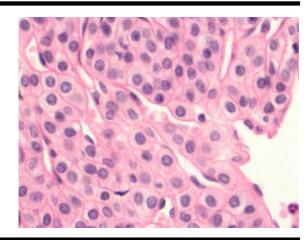

Myopericytoma/Myofibroma

Benign. Exist on a spectrum.

Myofibroma: Usu. Head/neck in first year of life.

Multinodular, well-circumscribed.

Biphasic: 1) immature-appearing plump spindled cells with staghorn vessels, 2) areas of more mature spindled cells in bundles and whorls.

Myopericytoma: Superficial mass in adults.

Nodular, well-circumscribed.

Concentric, multilayered growth of spindled cells around vessels.

Very richly vascular

IHC: Actin (+) other smooth muscle markers variable.

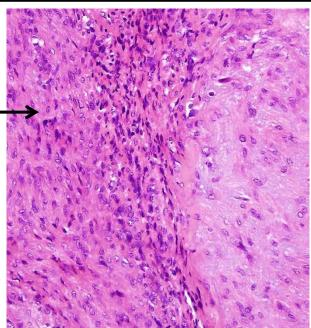

Perivascular Epithelioid Cell Tumor (PEComa)

Benign.

Often areas of <u>epithelioid tumor cells with abundant</u> <u>granular eosinophilic to clear cytoplasm</u> with round nuclei.

Associated with vessel walls in radial arrangement.

IHC: Express <u>melanocytic</u> (usu. HMB45, variable MelanA), and <u>smooth muscle</u> (Actins, desmin, etc..) markers.

A subset of cases are associated with Tuberous Sclerosis.

Can see in many sites/organs.

Includes Angiomyolipoma, Clear cell "sugar" tumor, and lymphangioleimyomatosis.

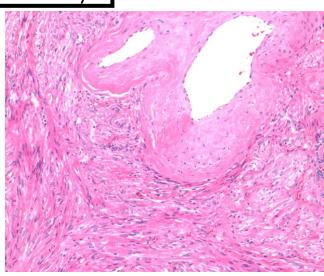

Smooth Muscle

IHC: SMA, Desmin, H-Caldesmon, Calponin (+)

Leiomyoma

Benign.

Can see commonly in dermis (derived from pilar muscles and vessels).

Very uncommon in deep soft tissue.

Cytologically bland spindled cells with cigar-shaped nuclei. Fascicular architecture.

No nuclear atypia. At most very rare mitoses (<1/50 HPF)



<u>Ill-defined</u>, dermal nodule composed of haphazardly arranged smooth muscle bundles/fascicles
Fascicles often <u>dissect between dermal collagen</u>
Often painful.

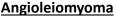

<u>Well-circumscribed</u> neoplasm composed of mature smooth muscle cells <u>arranged around prominent blood</u> vessels

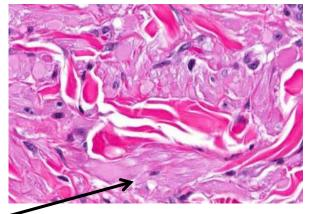

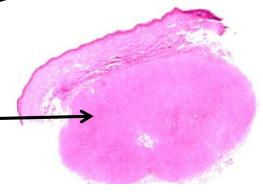

Leiomyosarcoma

Malignant. Poor prognosis.

Often in retroperitoneum of adults.

Often arise from veins.

Similar appearance to leiomyoma (fascicular architecture)

But often notable pleomorphism.

Mitotic activity, often atypical mitoses.

Necrosis.

Molecular: Complex karyotype

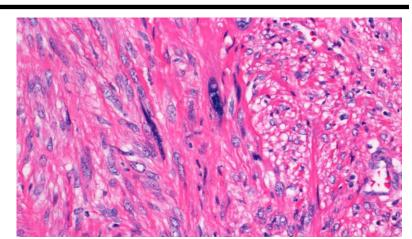

EBV-associated Smooth Muscle Tumor

Benign, but patients can get multiple primaries.

Seen in setting of immunodeficiency (e.g., HIV, post-transplant, etc...)

Mostly typical smooth muscle appearance (fascicular architecture, blunt-ended nuclei). Can see <u>tumor-infiltrating lymphs</u> and more "round cell" areas.

Molecular/IHC: Need to confirm EBV in tumor with EBER

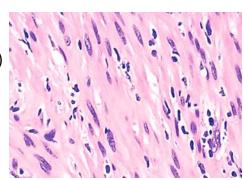

Skeletal Muscle Tumors

IHC: Most specific Myogenin, MyoD1

Also smooth muscle markers (e.g., Desmin, Actin)

Rhabdomyoma

Benign. But location/growth may cause problems (especially in heart)

Cardiac-type Rhabdomyoma:

Occur in hearts of infants and young children, often in the setting of Tuberous sclerosis.

Large, polygonal, vacuolated, cleared out, "spider cells"

Adult-type Rhabdomyoma:

Mature skeletal muscle differentiation.

Usu. Head and neck. Often pharynx or tongue.

Large, polygonal cells with abundant granular eosinophilic cytoplasm. Some spider cells

Unencapsulated, lobular growth.

Fetal-type Rhabdomyoma:

Usu. Head and neck. Any age.

Irregular bundles of immature skeletal muscle.

Myxoid background.

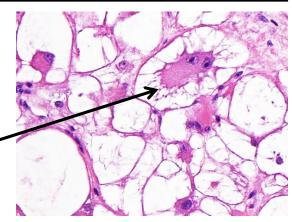

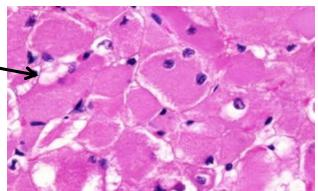

Embryonal Rhabdomyosarcoma

Malignant.

Most common soft tissue sarcoma in kids.

Occasional adult.

Usu. Head/Neck (e.g., nasal, tongue, etc..) or

Genitourinary (e.g., bladder, prostate, etc...)

Resembles embryonic skeletal muscle cells.

Some areas are hypercellular "small round blue cells." Other areas maturing with <u>rhabdoid cells</u> with abundant, eccentric eosinophilic cytoplasm, "tadpole cells," and "strap cells" (with cross striations)

Set in myxoid stroma

Botryoid type: Densely cellular layer below epithelial surface ("<u>cambium layer</u>") separated by hypocellular area. Polypoid surface nodules ("<u>grape-like</u>"). Usually projecting into mucosa-lined spaces (like vagina or nasal cavity)

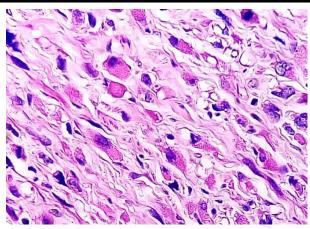

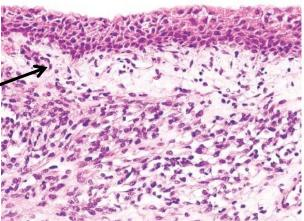

Alveolar Rhabdomyosarcoma

Malignant. <u>More aggressive</u> than Embryonal Rhabdo.

Often adolescents and young adults in deep soft tissue of extremities and sinuses.

<u>Highly cellular "small round blue cell" tumor.</u>

Monomorphous round nuclei.

Often <u>nest-like</u> arrangement (hence "alveolar"). Notable absence of strap cells, tadpole cells, etc...

Molecular: <u>FOXO1 fusions</u> with either PAX3 or PAX7

IHC: <u>Strong, diffuse Myogenin</u> suggests this Dx (often patchier in embryonal). Often patchy neuroendocrine staining.

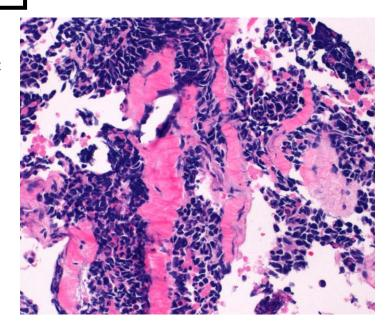

Pleomorphic Rhabdomyosarcoma

Malignant. Adults. Deep soft tissue.

<u>High-grade cytologically</u>: sheets of large, atypical cells. <u>Eosinophilic polygonal cells</u> to tadpole-like.

No embryonal or alveolar component. Resembles heterologous differentiation in carcinosarcomas.

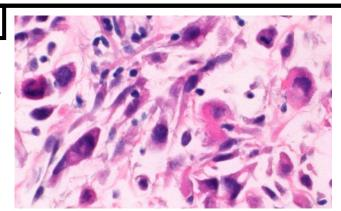

Spindle Cell Rhabdomyosarcoma

Malignant. Likely a variant of embryonal.
Usu. Young boys, esp. paratesticular.
Exclusively spindled cells with cigar-shaped nuclei.
Better prognosis than other Rhabdomyosarcomas.

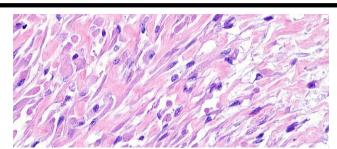

Sclerosing Rhabdomyosarcoma

Malignant. Usually adults in soft tissue.

Nests of <u>small round blue cells</u> in nests and single file. <u>Abundantly hyalinized, eosinophilic to basophilic</u> matrix.

IHC: Of note, MyoD1 is strongly positive, while Myogenin and desmin are only focal often.

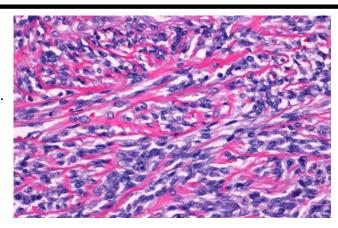

Fibrohistiocytic Tumors

Tenosynovial Giant Cell Tumor

Benign, but can be locally destructive.

Mixture of 1) <u>bland mononuclear cells</u>, 2) <u>foamy macrophages</u>, 3) <u>hemosiderin-laden macrophages</u>, and 4) <u>osteoclast-like giant cells</u>. Mononuclear cells are spindled to round with reniform/grooved nuclei. Mitoses common.

IHC: Mononuclear cells CD68, CD163 (+), scattered desmin.

Molecular: CSF1 gene rearrangements

Localized-type:

Discrete, rounded proliferation. Usually occurs in digits. Less aggressive. Often cure with excision.

Diffuse-type:

Grows in expansive sheets. Often in or around knee. Often intraarticular. Large. Destructive.

Aka "Pigmented Villonodular Synovitis" (PVNS)

Need to treat more aggressively.

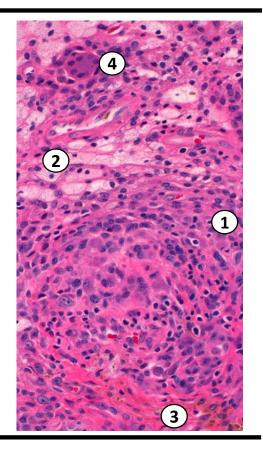

Fibrous Histiocytoma

Benign (generally). Neoplasm or Neoplasm-like (some seem to occur after trauma)

Fibroblastic and histiocytic cells arranged in short fascicles.

Dermatofibroma

In <u>Dermis</u> (most common site by far) Looks like a "<u>blue haze</u>" in the dermis

Tumors are grossly circumscribed but microscopically have irregular, often jagged borders <u>Collagen trapping at periphery</u> Overlying <u>epithelial basilar induction</u> with hyperpigmentation (may mimic BCC)

Lots of variants: Epithelioid, Cellular, Aneurysmal, etc...

IHC: <u>FXIIIA(+)</u>, CD163(+), CD68(+), CD34(-)

<u>"Deep Benign Fibrous Histiocytoma:"</u> If in deep soft tissue. Very rare.

<u>Plexiform Fibrohistiocytic tumor</u>: Plexiform architecture in deep soft tissue/dermis

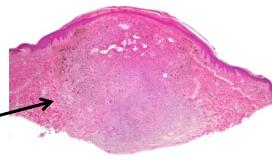

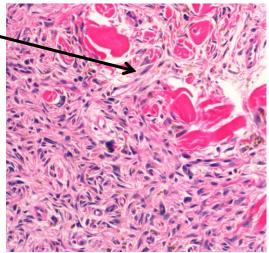

Vascular Tumors

Endothelial cells stain with: CD31, ERG, FLI1,

often CD34

Vascular Malformations

<u>Developmental</u> abnormalities (occur during <u>embryogenesis</u> in utero), that grow *with* the host. Static. Do not regress.

Arteriovenous Malformation (AVM)

Large, <u>tortuous arteries</u> with <u>fragmented elastic lamina</u> and associated with <u>thick-walled veins</u>. Variable small vessel component.

Most common in head/neck and brain.

Venous Malformations (Venous Hemangiomas)

Poorly-circumscribed collection of abnormal veins Vary in size/proportion.

Often abnormally thick or thin walls for size.

Includes: **Cavernous hemangiomas** (collection of large, dilated veins with thin walls)

<u>Cutaneous Capillovenous Malformation</u>

E.g. Telangiectasia. Often diagnosed clinically.
Associated with a variety of conditions (e.g., Osler-Weber-Rendu)

Intramuscular hemangioma

Small vessels within muscle. Often parallel.

Papillary Endothelial Hyperplasia

<u>Intravascular</u> exuberant proliferation of endothelial cells with fibrin.

Small papillae covered by a <u>single layer of endothelium</u> <u>with a collagenized fibrin core</u>. No atypia or mitoses. Papillae can fuse, forming anastomotic channels.

Main importance is that it can mimic angiosarcoma histologically. However, can be distinguished by exclusively intravascular growth and lack of mitoses/atypia.

aka Mason's Tumor

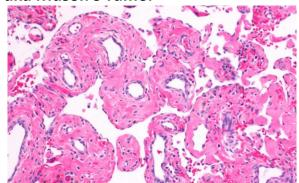

Bacillary Angiomatosis

Pseudo-neoplastic <u>vascular proliferation caused by Bartonella</u> (Gram-negative bacilli, also causes Cat scratch disease). Almost exclusively in immunocompromised adults, often AIDs. Often in skin/soft tissue.

Lobules of capillary-sized vessels with plump endothelium with clear cytoplasm. <u>Associated neutrophilic infiltrate</u>.

Stains: Warthin-starry highlights organisms

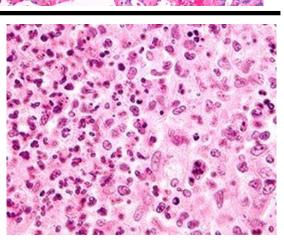

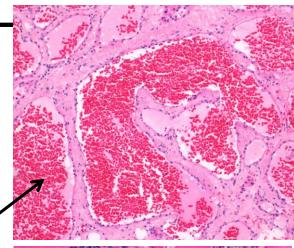

Hemangiomas

Benign vascular neoplasms. Often grow faster than patient. Categorized by vessels size/appearance.

Lobular Capillary Hemangioma ("Pyogenic granuloma")

Polypoid, exophytic on skin and mucosal surfaces.

Unclear if truly neoplastic.

Lobular arrangement of small capillaries with larger "feeder" vessel.

Myxoid stroma with inflammatory cells.

Infantile (Juvenile) Hemangioma

Starts as flat, red mark soon after birth \rightarrow grows to look like "strawberry" over several months \rightarrow regress over several years. Multinodular masses fed by single arteriole.

Appearance varies depending on phase.

IHC: Unique expression of <u>GLUT1</u> (not in other hemangiomas)

Rarer subtypes

Hobnail hemangioma Anastomosing hemangioma Spindle cell hemangioma

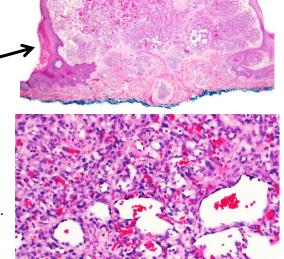

Epithelioid Hemangioma

aka Angiolymphoid hyperplasia with eosinophils

Benign.

Often young adults in superficial head and neck.

Circumscribed, subcutis. Large and deep.
Lobules of capillaries centered around larger vessel.

Endothelial cells are plump ("epithelioid"), projecting like tombstones into vessels. Round nuclei. Abundant eosinophilic cytoplasm. Associated inflammatory infiltrate rich in eosinophils.

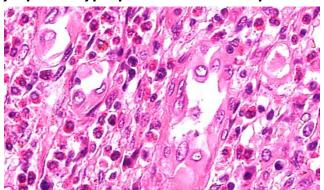

Lymphangioma

Benign. Often in <u>kids</u> during the first year of life. Associated with Turner syndrome (XO).

Thin-walled, <u>dilated lymphatic</u> vessels of different sizes, lined by flattened endothelium. Frequently surrounded by lymphoid aggregates.

Contain grossly "milky" lymphatic fluid.

IHC: Endothelium expresses D2-40 and PROX1 (specific for lymphatics). Also CD31.

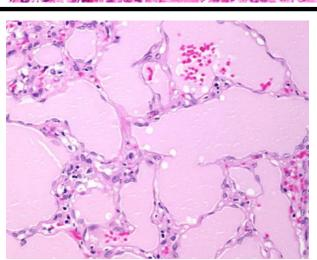

Kaposiform Hemangioendothelioma

Locally aggressive vascular tumor.

Exclusively in children.

Often associated with <u>Kasabach-Merrit</u> <u>phenomenon</u> (consumption of platelets \rightarrow thrombocytopenia)

Infiltrate soft tissue in "cannon-ball fashion." Different areas <u>have features of both capillary hemangioma and Kaposi sarcoma</u> (spindled cells).

Tightly coiled glomeruloid-like areas.

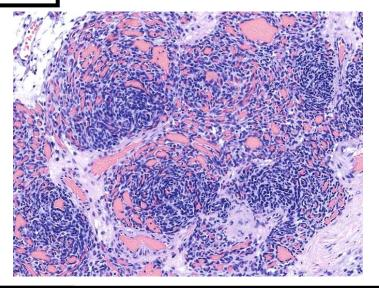

Epithelioid Hemangioendothelioma

Malignant (but less aggressive than angiosarcoma).

In soft tissue, often angiocentric, expanding wall and obliterating lumen. Also common in liver.

<u>Cords of epithelioid endothelial cells in myxohyaline stroma.</u>
<u>Eosinophilic cells with vacuoles containing erythrocytes</u> ("Blister cells").

IHC: CAMTA1 stain specific

Molecular: recurrent <u>CAMTA1-WWTR1 fusions</u>

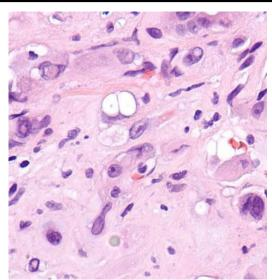

Kaposi Sarcoma

Locally aggressive. Often multiple cutaneous lesions Caused by <u>Human Herpes Virus 8</u> (HHV8) in all cases.

Can be Classic/Endemic, which are usually indolent, or associated with immunosuppression (either iatrogenically for organ transplantation or by AIDs), which is more aggressive often.

Proliferation of bland spindled cells with slit-like vascular spaces containing erythrocytes.

Often associated inflammatory infiltrate and hyaline globules.

IHC: HHV8

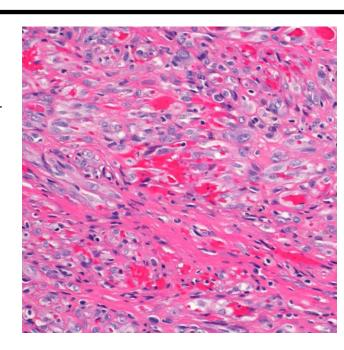

Pseudomyogenic Hemangioendothelioma

Rarely metastasize. Often develop additional nodules in same anatomic region. Often young men on leg.

Infiltrative sheets and fascicles of plump spindled cells. Abundant brightly eosinophilic cytoplasm (resembling rhabdomyoblasts, hence the name!). Vesicular nuclei.

IHC: CK AE1/AE3 (+), ERG(+), FOSB (+). CD31 (+/-),

INI1 intact.

Molecular: SERPINE1 and FOSB genes fusion

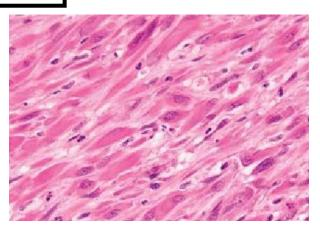

Atypical Vascular Lesion

Benign. Occur in <u>irradiated skin (often of breast)</u>. Often small/multiple.

Irregularly-shaped thin-walled vessels with branching and anastomosing growth. Lined by a single layer of endothelium with some hobnailing and hyperchromasia.

NO endothelial cell multilayering or true cytologic atypia

IHC/Molecular: No MYC overexpression/amplification.

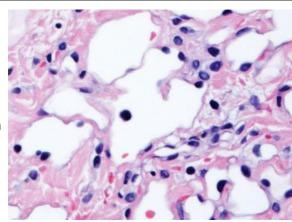

Angiosarcoma

Malignant. Very aggressive. Typically elderly.

Variable degrees of vascular differentiation.

Some areas show well-formed anastomosing vessels, while other areas may show solid sheets of high-grade cells.

Can be epithelioid or spindled.

Often extensive hemorrhage.

Unlike benign lesions: significant cytologic atypia, necrosis, endothelial cells piling up, and mitotic figures (although mitoses can be seen in some benign tumors)

Grade does **not** predict prognosis (all aggressive)

Post-radiation angiosarcoma of the breast:

Occurs after radiation (usu. ~5yrs).

<u>High-level amplification of MYC</u> (by IHC or FISH) is a hallmark of this lesion.

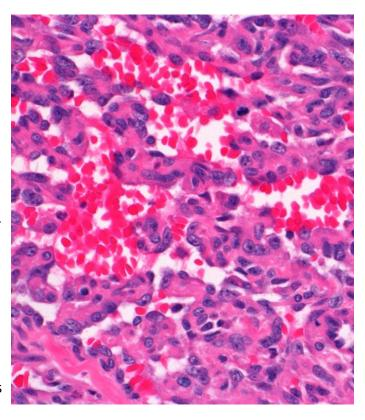

Tumors of Uncertain Differentiation

Myxoma

Benign. Adults.

Uniform, cytologically <u>bland</u>, small spindled to stellate cells in abundant myxoid stroma.

Can show cystic change and/or have more slightly more cellular areas. Grossly look like jelly.

Notably: No atypia or mitoses (otherwise consider myxofibrosarcoma)

Intramuscular:

Within muscle. Frequent GNAS mutations. Intramuscular myxoma + fibrous dysplasia = Mazabraud syndrome (both have GNAS mutations)

Juxta-articular:

Vicinity of a large joint (usu. Knee) Lacks GNAS mutations.

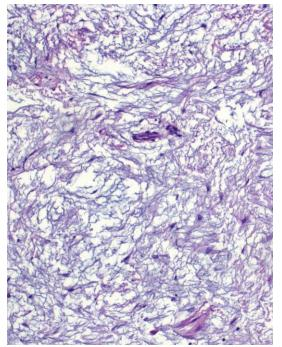

Deep ("Aggressive") Angiomyxoma

<u>Benign</u> (despite name!), but frequent recurrences Adult women in pelvicoperineal region.

Small spindled to stellate cells in a loosely collagenized, myxoid stroma. Scattered vessels of varying size. Scant eosinophilic cytoplasm.

Larger spindled myoid cells congregate around larger vessels and nerves.

IHC: ER, PR (+), Variable desmin and actin.
Molecular: HMGA2 rearrangements frequently.

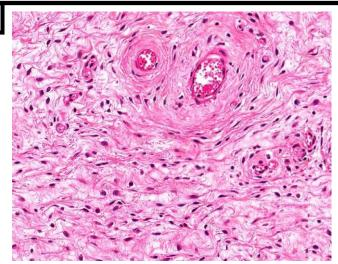

Extrarenal Rhabdoid Tumor

Malignant. Very aggressive! Mainly infants and children.

Characteristic "rhabdoid" cells (Large, round/polygonal cells with abundant, eccentric, glassy eosinophilic cytoplasmic inclusions and vesicular nuclei with prominent nucleoli)

Morphologically/genetically identical to Rhabdoid tumors in kidney and brain of kids.

IHC/Molecular: <u>SMARCB1 (INI1) loss/inactivation</u> CAM5.2 (+) in inclusions.

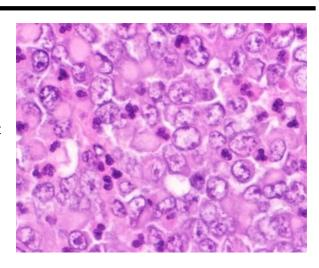

Ossifying Fibromyxoid Tumor

Usually benign with potential with recurrence.

Lobules of uniform, <u>monomorphous round to</u> <u>spindled cells</u> arranged in cords surrounded by fibromyxoid stroma.

Circumscribed mass with <u>peripheral zones of</u> metaplastic bone.

IHC: <u>S100 (+)</u>, Desmin (+/-)

Molecular: PHF1 rearrangements

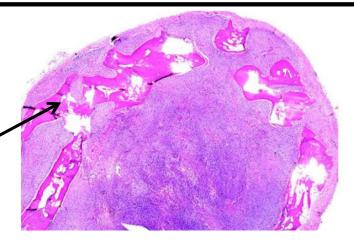

Angiomatoid Fibrous Histiocytoma

Indolent with very rare recurrence. Most commonly young.

Often pericapsular <u>cuffing of lymphocytes</u> (mimicking a lymph node) Nodules of spindled/histiocytoid cells with syncytial growth. Pseudoangiomatoid spaces full of blood. Thick fibrous capsule.

IHC: Variable desmin and EMA.

Molecular: EWSR1-CREB1 fusions.

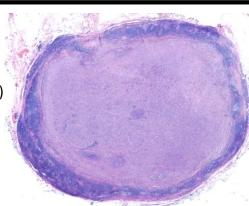

Ectopic Hamartomatous Thymoma

Benign. Exclusively in the <u>lower neck region</u>. Often adults. Despite name, no evidence of thymic origin/differentiation.

<u>Haphazard blending of spindle cells, epithelial islands and adipocytes</u>.

Some spindled cells show "lattice-like" growth. Islands of often squamous epithelium blend with spindled cells.

IHC: Epithelium stains with keratins. Plump spindled cells express actin. Delicate spindled cells express CD34.

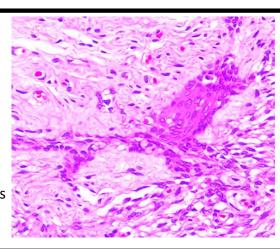

Phosphaturic Mesenchymal Tumor

Most tumors are benign (but cause significant side-effects!). <u>Produce FGF23 \rightarrow causes tumor-induced osteomalacia</u> by inhibiting renal proximal tubule phosphate reuptake.

Bland spindled to stellate cells with produce unusual hyalinized "smudgy" matrix with "grungy" or flocculent calcifications.

FGF23 can be demonstrated by testing blood or by IHC.

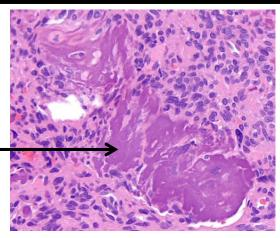

Clear Cell Sarcoma of Soft Tissue

aka Malignant Melanoma of Soft Parts

Malignant. Typically young adults.

Characteristic <u>nested growth</u> with dividing collagenous bands.

Epithelioid (mostly) to spindled cells with palely eosinophilic to amphophilic (despite name) with <u>vesicular nuclei</u> and prominent nucleoli. Scattered multinucleated giant cells.

IHC: <u>Expresses melanocytic markers</u> (S100, HMB45, MITF, etc..)

Molecular: EWSR1-ATF1 fusions

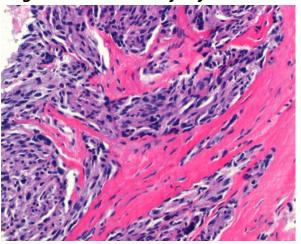

Extraskeletal Myxoid Chondrosarcoma

Malignant. Prolonged survival, but frequent, metastases.

Despite name, no overt cartilaginous differentiation! Abundant <u>myxoid matrix</u> with cords, clusters, networks, and nests of cells with modest amounts of <u>eosinophilic cytoplasm</u> and round/oval nuclei.

"AT&T tumor" → "reach out and touch someone" → <u>cells are</u> often reaching out to touch each other.

Molecular: NR4A3 fusions, often with EWSR1 or TAF15

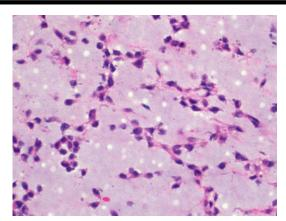

Think: PHAT

Pleomorphic Hyalinizing Angiectatic Tumor/ Hemosiderotic Fibrolipomatous Tumor

Malignant. Usually adults in soft tissue. Often on foot.

PHAT:

Prominent <u>thin-walled ectatic blood vessels</u> lined by fibrin. Embedded in spindled to pleomorphic cells with <u>intranuclear inclusions and fine hemosiderin granules</u>.

Hemosiderotic Fibrolipomatous Tumor:

Thought to represent early PHAT. Can be by itself or at periphery of PHAT.

<u>Adipocytes with admixed hemosiderin-laden spindled cells</u>, hemosiderin-laden macrophages, and scattered inflammation.

IHC: CD34 (+)

Molecular: Both have recurrent TGFBR3 and/or MGEA5

rearrangements

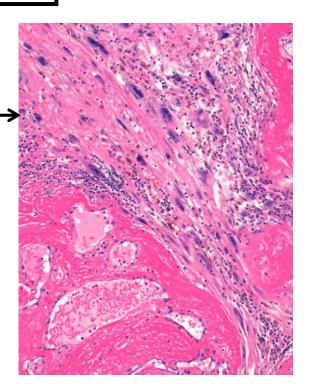

Synovial Sarcoma

Malignant. Usually young adults.

Often soft tissue, but also common in Thorax and Head/Neck.

Monophasic SS → Just spindled component.

Biphasic SS → Spindled and epithelioid component.

<u>Fairly uniform spindled cells with relatively little cytoplasm.</u>

Ovoid, "stubby," nuclei with hyperchromatic granular chromatin and small nucleoli. Can see "Stag-horn" vessels.

Epithelial cells arranged in nests and glands with paler cytoplasm and vesicular nuclei.

IHC: Patchy EMA and CK (particularly strong in epithelial areas). Usu. CD99 (+). TLE-1 (+)

Molecular: <u>SS18-SSX gene fusions t(X;18)</u>

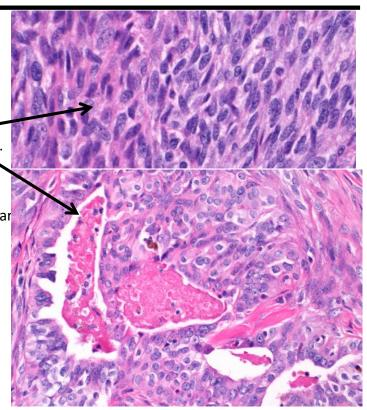

Epithelioid Sarcoma

Malignant. Often youngish adults.

Classic/conventional type:

Cellular nodules of epithelioid to spindled cells with central degeneration/necrosis → <u>looks vaguely granulomatous</u>.

Vesicular chromatin and eosinophilic cytoplasm.

Proximal type:

Multinodular and sheet-like growth of large pleomorphic cells large vesicular nuclei and <u>prominent nucleoli</u>. Often <u>Rhabdoid-appearing</u>.

IHC: INI1 loss; Cytokeratin/EMA and CD34 (+)

Molecular: Complex, but SMARCB1 (INI1) deletions/loss.

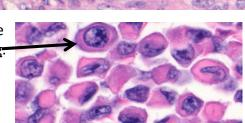

Alveolar Soft Part Sarcoma

Malignant. Often young adults.

Organoid nests of large, uniform, epithelioid cells with abundant, eosinophilic, granular cytoplasm. Round nuclei with prominent nucleoli.

PAS demonstrates <u>rhomboid or rod-shaped</u> <u>intracytoplasmic inclusions</u>.

IHC: TFE3 (+), S100 and Desmin (-/+)

Molecular: ASPSCR1-TFE3 Fusion

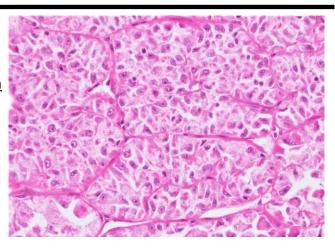

Ewing Sarcoma

Malignant. Variable neuroectodermal differentiation. Often arises in the bone of young (but can see in many organs; Chest wall = Askin tumor).

Usually uniform, small, round, blue cells with sheet-like to lobular, growth pattern with variable necrosis

IHC: Strong, membranous CD99 staining (Sensitive, but not specific staining)

Cytoplasmic glycogen stains with PAS

Molecular: EWSR1 fusion (with FLI-1 or ERG) t(11;22)

Can see pseudorossettes,



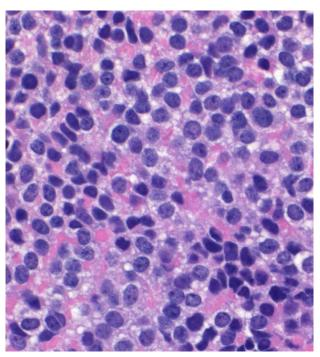

CIC-rearranged Sarcomas

Malignant. More aggressive the Ewing. Often young adults in soft tissue.

Solid proliferation of small round cells (like Ewing sarcoma).

Scant eosinophilic to clear cytoplasm. Geographic necrosis usually present.

IHC: WT1 (+), variable CD99

Molecular: CIC-DUX4 fusions

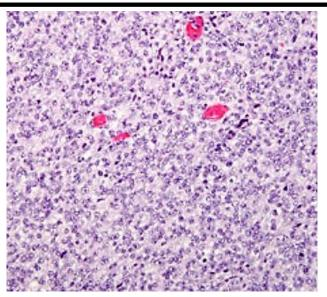

BCOR-rearranged Sarcomas

Malignant. Outcome similar to Ewing. Often in bone or soft tissue of young.

Solid proliferation of mostly small round cells with monomorphic round nuclei, fine chromatin, and delicate capillary network.

Sometimes partially spindled.

IHC: SATB2

Molecular: BCOR fusion with either CCNB3 or MAML3

or a BCOR internal tandem duplication.

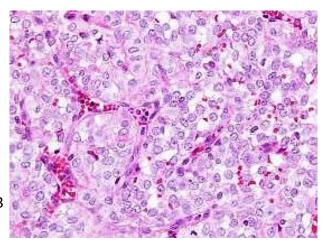

Solitary Fibrous Tumor ("SFT")

Old name: Hemangiopericytoma

(referred to cellular tumors on a spectrum with SFT)

Usually benign.

Adults in deep soft tissue or serosal surfaces (classically lung/pleura).

"Patternless pattern" of varying cellularity of bland spindled cells with varying amounts of collagenized stroma.

Prominent "Staghorn vessels" (dilated, thin-walled, branching vessels).

Can be hyalinized or myxoid.

IHC: <u>STAT6 (+)</u>. Also, CD34, CD99 (+, but variable).

Molecular: NAB2/STAT6 gene fusion

Factors associated with malignant behavior: Numerous mitoses (esp. >4/10 HPF), Large size (esp. >15 cm), and tumor necrosis.

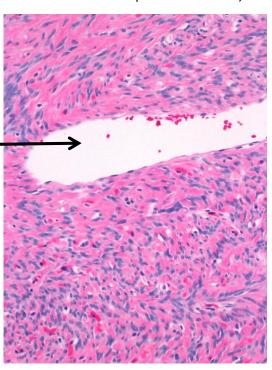

Intimal Sarcoma

Malignant.

<u>Arises in large blood vessels</u> of systemic and pulmonary circulation. Characteristic <u>predominantly intraluminal growth</u> with obstruction of blood flow and seeding tumor emboli.

Mild to severely <u>pleomorphic spindled cells</u> with necrosis, nuclear pleomorphism, and mitoses. Can have myxoid or fascicular areas.

IHC: <u>MDM2 (+)</u>

Molecular: Amplification of MDM2/CDK4 (like in ALT/WDL)

Undifferentiated Sarcoma

A sarcoma with no identifiable line of differentiation. Heterogeneous group and <u>diagnosis of exclusion</u>. Subclassify based on histologic appearance.

<u>Undifferentiated Pleomorphic Sarcoma</u>
(aka Malignant Fibrous Histiocytoma (MFH)
Wildly pleomorphic cells.
Complex karyotypes

Undifferentiated Spindle Cell Sarcoma Undifferentiated Round Cell Sarcoma Undifferentiated Epithelioid Sarcoma

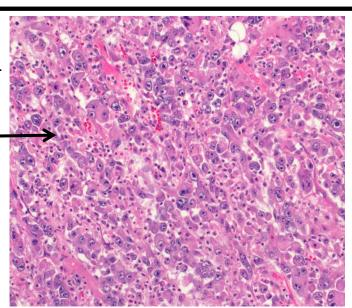

Pattern-Based Approach

Modified from/inspired by: "Practical Soft Tissue Pathology" by Jason Hornick

General Comments: Although a pattern-based approach is very useful, in many cases you might have a good idea of the Dx via "instant pattern recognition." Nevertheless, it can be helpful to judiciously consider mimickers and other diagnoses based on a pattern-based approach.

Myxoid

IHC to consider: S100, Desmin, CK AE1/AE3

Myxoma

Neurofibroma

Perineurioma

Neurothekeoma

Spindle cell lipoma

Nodular fasciitis

Ossifying fibromyxoid tumor

Myxoid liposarcoma

Myxofibrosarcoma

Extraskeletal myxoid chondrosarcoma

Low-grad fibromyxoid sarcoma

Myoepithelioma

Myoepithelial carcinoma

Myxoinflammatory fibroblastic sarcoma

Aggressive angiomyxoma

Chordoma

Note: Some people prefer SOX10 over S100

Pleomorphic

IHC to consider: S100, Desmin, CD45, CK AE1/AE3, MDM2, ERG

Undifferentiated pleomorphic sarcoma

Pleomorphic leiomyosarcoma

Pleomorphic liposarcoma

Pleomorphic rhabdomyosarcoma

Dedifferentiated liposarcoma

Myxoinflammatory fibroblastic sarcoma

Pleomorphic angiectatic tumor

Myxofibrosarcoma

Angiosarcoma

Extraskeletal osteosarcoma

Pleomorphic fibroma

Pleomorphic dermal sarcoma

Atypical fibroxanthoma

Schwannoma/Neurofibroma with ancient change

Metastatic carcinoma

Round cell

IHC to consider: S100, Desmin, CK AE1/AE3, CD45, CD99, TdT, WT-1, Synaptophysin,

Ewing sarcoma

Alveolar rhabdomyosarcoma

Round cell liposarcoma

Desmoplastic small round cell tumor

Synovial sarcoma

Mesenchymal chondrosarcoma

CIC-rearranged sarcomas

BCOR-rearranged sarcomas

Lymphoma/Leukemia

Wilm's tumor

Neuroblastoma

Spindled Cells

IHC to consider: S100, Desmin, SMA, CK AE1/AE3, p40, β-catenin, MUC4, CD34, CD31, CD117

Nodular fasciitis

Inflammatory myofibroblastic tumor

Myofibroma/myopericytoma
Fibrous hamartoma of infancy
Calcifying aponeurotic fibroma

Fibromatosis
Schwannoma
Neurofibroma
Perineurioma
Ganglioneuroma
Spindle cell lipoma

Leiomyoma Leiomyosarcoma

GIST MPNST

Synovial sarcoma

Biphenotypic sinonsasal sarcoma

DFSP

Low-grade fibroblastic sarcoma

Embryonal/Spindled rhabdomyosarcoma

Kaposi sarcoma Angiosarcoma

Fibrous histiocytoma

Dedifferentiated liposarcoma Follicular dendritic cell sarcoma

Solitary fibrous tumor Aggressive angiomyxoma

Myxofibrosarcoma Fibroma (several kinds)

Myofibroblastoma (mammary-type) Hemosiderotic fibrolipomatous tumor

Epithelioid

IHC to consider: S100, Desmin, CD45, CK AE1/AE3, ERG, CD68,

INI1,

Epithelioid schwannoma
Epithelioid hemangioma

Epithelioid sarcoma

Extrarenal rhabdoid tumor

Epithelioid MPNST

Tenosynovial giant cell tumor Myoepithelioma/carcinoma

GIST PEComa Meningioma Clear cell sarcoma

Alveolar soft part sarcoma Ossifying fibromyxoid tumor

Granular cell tumor

Juvenile xanthogranuloma

Glomus tumor

Epithelioid angiosarcoma Metastatic carcinoma Metastatic melanoma

Biphasic

IHC to consider: S100, CK AE1/AE3, MDM2, SMA, H3K27me3

Carcinosarcoma

Biphasic synovial sarcoma

MPNST (with heterologous differentiation)

Ectopic hamartomatous thymoma

Dedifferentiated liposarcoma

Myoepithelioma/carcinoma

Tumor Behavior

"Beyond Benign and Malignant"

Soft tissue tumors can have varied behavior that often exits more on a spectrum than carcinomas making specific subtyping (if possible) of considerable clinical importance. While some tumors (e.g., fibromatosis) are benign (meaning that they do not metastasize), they can nevertheless be locally destructive and recurrent.

For sarcomas, which are by definition malignant, histologic type alone often does not provide sufficient information for predicting clinical behavior and treatment planning. As such, the tumors must also be graded, most often using the French Federation of Cancer Centers Sarcoma Group (FNCLCC) system.

French Grading System (FNCLCC)

adiii 8 3 y see iii (i i t e z e e j		
Tumor Differentiation		
Sarcomas closely resemble normal adult tissue		
Sarcomas for which histologic typing is certain (e.g., myxoid liposarcoma)		
Embryonal or undifferentiated sarcomas, sarcomas of doubtful subtype		
Mitotic Count (per 40x field)		
0-9 mitoses per 10 HPF		
10-19 mitoses per 10 HPF		
≥20 mitoses per 10 HPF		
Tumor Necrosis		
No necrosis		
<50% necrosis		

Total Score	Grade
2-3	Grade 1
4-5	Grade 2
6-8	Grade 3

Histologic Type	Score	
ALT/WDL	1	
Myxoid liposarcoma	2	
Round cell liposarcoma	3	
Pleomorphic liposarcoma	3	
Dedifferentiated liposarcoma	3	
Fibrosarcoma	2	
Myxofibrosarcoma	2	
Undifferentiated Pleomorphic Sarcoma	3	
Well-differentiated leiomyosarcoma	1	
Conventional leiomyosarcoma	2	
Poorly-differentiated leiomyosarcoma	3	
Low-grade fibromyxoid sarcoma	3	
Sclerosing epithelioid sarcoma	2	
Synovial sarcoma	3	
DFSP	1	
Pleomorphic rhabdomyosarcoma	3	
Mesenchymal chondrosarcoma	3	
Extra-skeletal osteosarcoma	3	
Ewing sarcoma	3	
Malignant rhabdoid tumor	3	
Undifferentiated sarcoma, NOS	3	

The following tumors are <u>not</u> graded: GIST, alveolar and embryonal rhabdomyosarcoma, MPNST, angiosarcoma, extraskeletal myxoid chondrosarcoma, clear cell sarcoma, alveolar soft part sarcoma, and epithelioid sarcoma.