Waseem Al-Jameel, BVMS, MSc, PhD

Lecturer, Department of Pathology and Poultry Diseases College of Veterinary Medicine, University of Mosul, Mosul, Iraq https://orcid.org/0000-0001-9785-3074

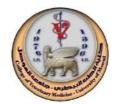

https://www.researchgate.net/profile/Waseem_Al-Jameel3

Practical Pathology/ Necrosis | Part I | 3rd year

2019

Necrosis

□ Necrosis

Necrosis: is the morphological changes that follow cell death in the living tissue or organ.

- Causes of Necrosis
- ✓ Anoxia
- ✓ Ischemia
- ✓ Physical agents
- ✓ Chemical agents
- ✓ Biological agents

√

Pathogenesis

Necrotic changes in the tissues are caused by:

• Digestion of the cell by enzymes

Autolysis: digestion of the cell by enzymes derived from their own lysosomes.

Heterolysis: digestion of the cell by enzymes derived from the lysosomes of leukocytes.

• Denaturation of protein

Denaturation of proteins caused by intracellular acidosis due to cell membrane injury.



□ Changes in Necrosis

Changes in nucleus

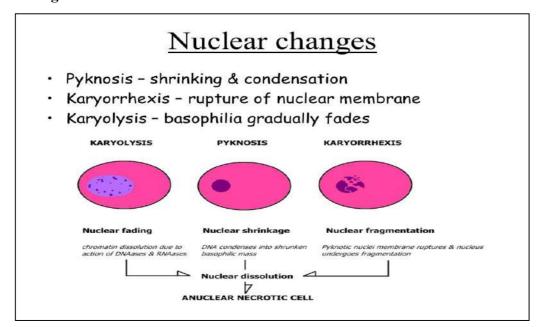

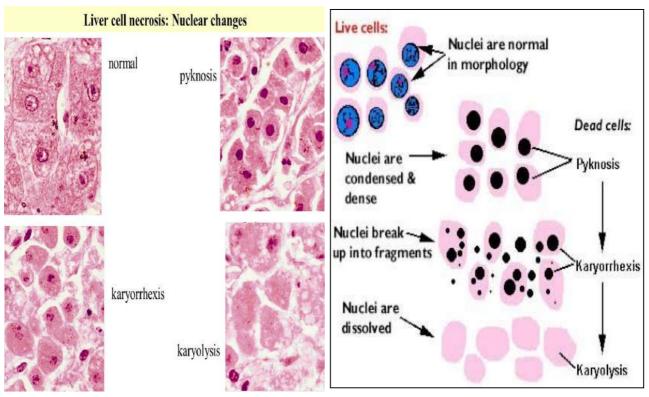



☐ Changes in cytoplasm

- Cytoplasm become more eosinophilic due to loss of RNA and denaturation of cytoplasmic proteins.
- Cytoplasm becomes opaque.

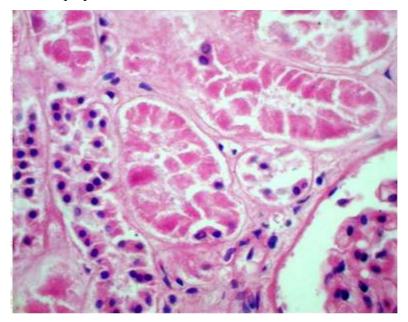

□ Coagulative Necrosis

- In this type of necrosis, the necrotic cell retain its cellular outline for several days.
- Coagulative necrosis typically occurs in solid organs such as kideny, heart and adrenal gland usually as a result of deficient blood supply and anoxia e.g. myocardial infarction.
- Morphology:
- Preservation of basic structural outline of the coagulated cells.
- Appears as a mass of coagulated, pink staining homogenous cytoplasm.

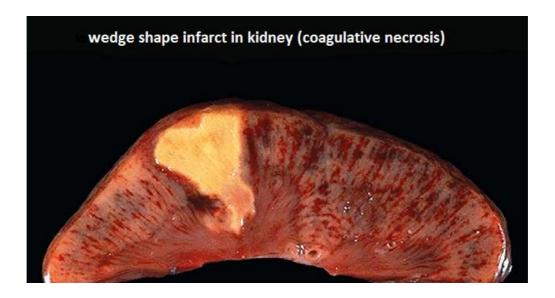



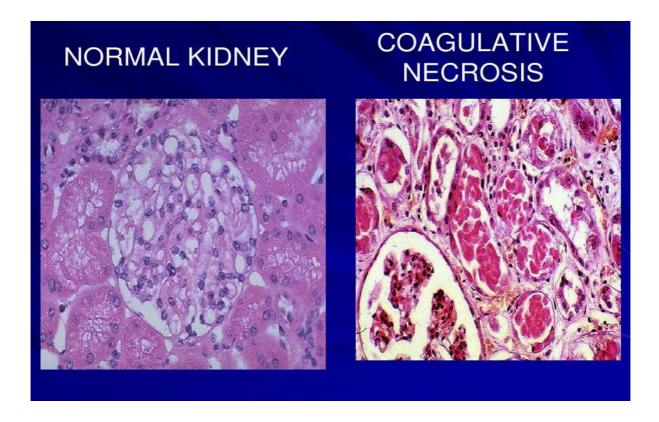

Diagnosis: Coagulative Necrosis.

Organ: kidney.
Stain: H&E.

Lesion:

1- Loss of cellular details of tissue and the outline of the tissue is remained.

2- Pyknosis of nuclei of epithelial cells lining the renal tubules in addition to karyorrhexis & karyolysis.

3- Cytoplasm of these cells become granular and eosinophilic

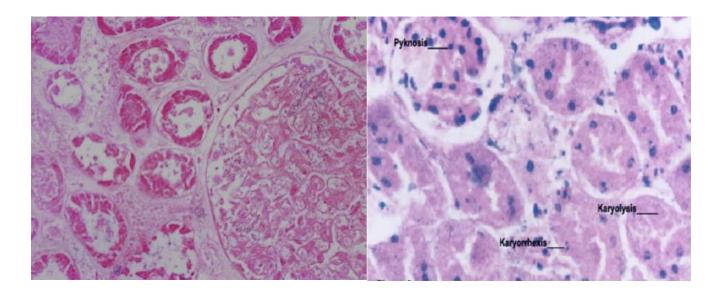



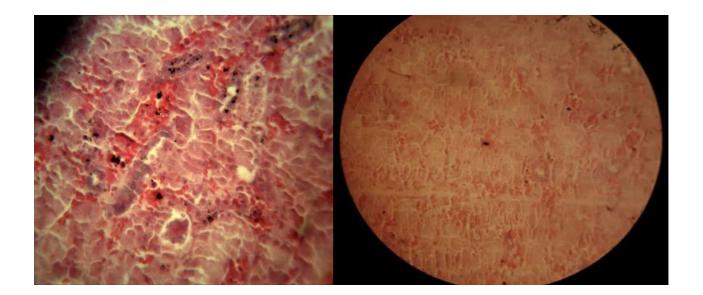

□ Liquefactive Necrosis

- Liquefactive necrosis is a form of necrosis in which dead tissue turns into a liquid substance.
- Liquefactive necrosis is usually caused by bacterial or fungal infections that damage cells.
- In liquefactive necrosis, the affected cell is completely digested by hydrolytic enzymes, resulting in a soft, circumscribed lesion consisting of pus and the fluid remains of necrotic tissue. Dead leukocytes will remain as a creamy yellow pus.

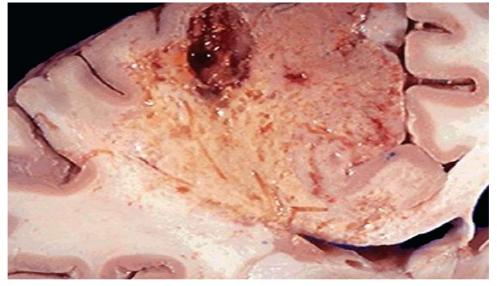

Liquefactive necrosis of the brain tissue



Diagnosis: Liquefactive Necrosis.

Organ: Liver.
Stain: H&E

Lesion:

1. Disappearance of architectural & cellular details of tissue.

- 2. Presence of many necrotic foci surrounded by cellular debris
- 3. There is pink liquid material & it is represented the pus
- 4. The necrotic area is surrounded by inflammatory cells represented by the live & dead neutrophils (line of demarcation).

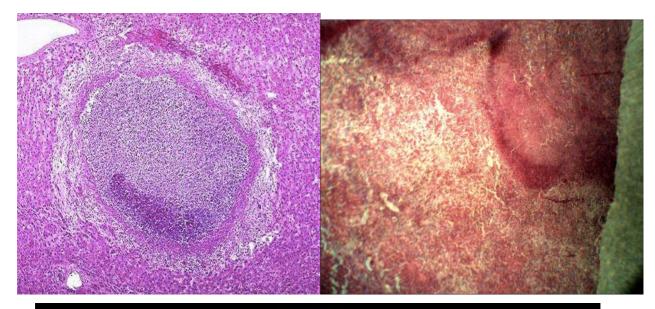

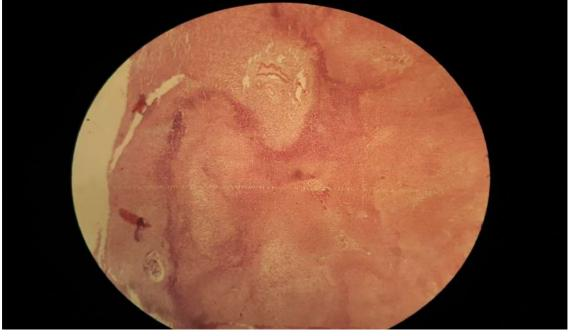



□ Caseous Necrosis

- Typically seen with specific bacterial diseases eg. TB.
- Gross Appearance: White, soft, cheesy-looking material
- Microscopic: A uniformly eosinophilic center (necrosis) surrounded by a collar of lymphocytes and activated macrophages (giant cells, epithelioid cells).

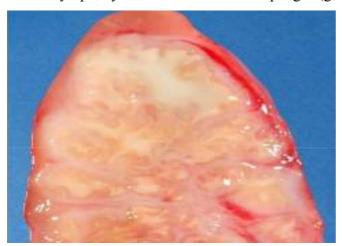

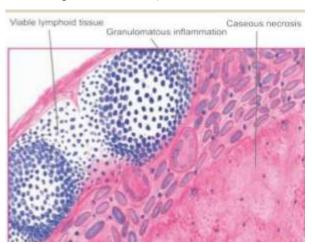

Diagnosis: Caseous Necrosis

Organ: Lymph node

Stain: H&E

Lesion:

1. Loss of cellular & architectural details of tissue.

- 2. Presence of homogenous pink material in the outer of necrotic area surrounded by phagocytes, plasma cells, lymphocytes, epitheliod cells & langhans giant cells.
- 3. Blue patches in the center of necrotic tissue which represent calcium salt deposition.







